

# Hedmark University College

Faculty of applied ecology and agriculture

## BRAGE

Hedmark University College's Open Research Archive

http://brage.bibsys.no/hhe/

This is the author's version of the article published in

## European Journal of Wildlife Research

The article has been peer-reviewed, but does not include the publisher's layout, page numbers and proof-corrections

Citation for the published paper:

Léchenne, M. S., Arnemo, J. M., Bröjer, C., Andrén, H., & Ågren, E. O. (2012). Mortalities due to constipation and dystocia caused by intraperitoneal radiotransmitters in Eurasian lynx (Lynx lynx). *European Journal of Wildlife Research, 58*(2), 503-506.

http://dx.doi.org10.1007/s10344-011-0572-4

1	Mortalities due to constipation and dystocia caused by
2	intraperitoneal radio-transmitters in Eurasian lynx (Lynx lynx)
3	Monique S. Léchenne . Caroline Bröjer . Jon M. Arnemo . Henrik Andrén . Erik O.
4	Ågren
5	
6	Monique S. Léchenne
7	Dept. of Epidemiology and Public Health,
8	Swiss Tropical and Public Health Institute
9	PO Box, 4002 Basel, Switzerland
10	
11	Jon M. Arnemo
12	Department of Forestry and Wildlife Management,
13	Hedmark University College
14	NO-2480 Koppang, Norway
15	Department of Wildlife, Fish and Environmental Studies
16	Swedish University of Agricultural Sciences
17	SE-901 83 Umeå, Sweden
18	
19	Henrik Andrén
20	Department of ecology
21	Swedish University of Agricultural Sciences
22	Grimsö wildlife research station
23	SE-730 91 Riddarhyttan, Sweden
24	
25	Caroline Bröjer . Erik O. Ågren (🖂)
26	Department of Pathology and Wildlife Disease,
27	National Veterinary Institute
28	SE-751 89 Uppsala, Sweden
29	e-mail: erik.agren@sva.se

1

2	Abstract Three lynx (Lynx lynx) were found dead following complications after a surgically implanted free
3	floating intraperitoneal radio-transmitter became lodged within the pelvic canal. Two yearling lynx died due to
4	consequences following severe constipation as the transmitter compressed the colon. Both were emaciated, with
5	no abdominal or intrapelvic fat, which allowed the transmitter implant to fit into the pelvic canal. An adult
6	female lynx died of dystocia when the pelvic birth canal was blocked by the transmitter when parturition began,
7	leading to uterine rupture and subsequent peritonitis. A total of 41 lynx was implanted with this type of
8	intraperitoneal transmitter in Scandinavia 1997-2002. After the three transmitter-associated mortalities, the
9	transmitter type used in lynx cubs was exchanged for another model, and further fatalities due to the implants
10	have not been documented.
11	
12	Keywords Implant . Lynx . Mortality . Radio-transmitter . Wildlife
13	
14	Introduction
15	Intraperitoneal radio-transmitters are widely used for studying large carnivores such as lynx (Lynx lynx)
16	(Arnemo et al. 1999), wolverines (Gulo gulo) (Persson et al. 2003) and bears (Ursus arctos) (Arnemo et al.
17	2007), and are fundamental for the success of many wildlife research projects. There are several advantages of
18	implantable compared to external transmitters, such as avoiding collar or harness pressure necrosis (Koehler et
19	al. 2001), less change of behaviour (Garshelis and Siniff 1983), avoiding external equipment attachment
20	difficulties (Hernandez-Divers et al. 2001) and enabling acquirement of physiological data. Abdominal implants
21	give fewer complications than subcutaneous implants, as shown in Eurasian badgers (Meles meles) (Agren et al.
22	2000) and North American beavers (Castor canadensis) (Davis et al. 1984). When lesions or mortality arises due
23	to human intervention in wildlife (e.g. by applying radio-transmitters), it is important to react promptly out of
24	both ethical and animal welfare concerns. This short communication describes three cases of mortality in lynx
25	directly linked to the use of an intra-peritoneal transmitter.
26	
27	Materials and Methods
28	The cases were identified by searching the necropsy database at the National Veterinary Institute (SVA),
29	Uppsala Sweden for a cause of death in lynx involving implanted transmitters. The implant type used in all three

30 cases was Telonics®, IMP/150/L, weight 20 g, cylindrical shape 5.3 cm long and 2.3 cm in diameter, with a six-

month battery life at 40 pulses per minute. Between 1997 and 2002, this transmitter type had been used in 41 animals in the Scandlynx Project (Scandlynx 2009). Surgical procedures in the three lynx were performed as described by Arnemo et al. (1999) for intraperitoneal implantation of radio-transmitters, at an estimated age of 6 to 8 weeks, when the average body weight was 1.7 kg. To avoid the stress of recapture and additional surgery, a decision was made to not remove the implanted transmitters after the batteries had expired (Arnemo et al. 1999).

6

### 7 **Results**

8 The SVA database on lynx necropsies contained three cases where transmitters were involved as a cause of 9 death. The first case was a female yearling lynx, about eight months old. The transmitter had been implanted in 10 July 1999 in Örebro County (N 59° E 15°) and the lynx was found dead six months later, in the same county. At 11 necropsy, the body was emaciated and weighed 7.0 kg. The stomach and small intestine were markedly dilated 12 by copious amounts of red-brown watery fluid and there was petecchial hemorrhage in the gastric mucosa. The 13 abdominal part of the large intestine was severely dilated and filled with abundant firm faecal material, anterior 14 to the pelvic canal. The transmitter was found within the pelvic canal where it compressed the intra-pelvic 15 section of the colon and the rectum, causing constipation. There was no fibrous capsule surrounding the 16 transmitter. Cause of death was emaciation and circulatory collapse as a consequence of the advanced 17 constipation caused by the radio-transmitter completely obstructing the colonic passing of fecal matter. 18 The second case was a yearling male lynx, about nine months old. The animal was implanted with a transmitter 19 in June 2001, also in Örebro County and was found dead eight months later, in the same county. At necropsy, the 20 carcass was emaciated, with severe muscle atrophy, and weighed 7.4 kg. The transmitter was found in the pelvic 21 canal (Fig. 1a), compressing the colon. There was marked dilation of the abdominal part of the large intestine, 22 which was filled with brown, firm faecal material proximal to the transmitter (Fig.1b). The colon wall adjacent 23 to the transmitter was darkly discoloured and necrotic. A perforation of the intestinal wall (Fig.1b), had led to 24 leakage of intestinal contents into the abdominal cavity, resulting in a marked suppurative peritonitis which was 25 considered the ultimate cause of death. There was no fibrous encapsulation of the transmitter, which was easily 26 extracted from the pelvic canal at necropsy (Fig.1b). 27 The third case was a six-year-old female lynx found dead in May 2006 in Västmanland County (N 59° E 15°).

28 The intra-peritoneal transmitter had been implanted when the lynx was about eight weeks old, in the same

29 county. At necropsy, body weight was 15.8 kg, and body condition was slightly below normal. The female was

30 giving birth to two full-term kittens when she died. Both kittens were macerated, indicating in-utero death at

1 least several days before the female died. One kitten was found in a normal birthing position, with head first in 2 the birth canal, partly within the open cervix (Fig. 2). The radio-transmitter was lodged entirely within the pelvic 3 canal, adjacent to and compressing the cervix and vagina, and thereby limiting the diameter of the birth canal. 4 The transmitter was not enclosed in a fibrous capsule. The second kitten was still within a uterus horn. The 5 uterus was generally severely oedematous and congested, and there was a 1.5 cm linear intravital rupture with 6 hemorrhage along the rupture edges. The peritoneum and serosal surfaces of abdominal organs were congested 7 and covered in fibrinoid flocculent material and green and red-brown discoloured exudates. The cause of death 8 was determined to be peritonitis following dystocia, with uterine rupture secondary to the transmitter lodging 9 within the pelvic canal.

10

#### 11 Discussion

The three mortalities can be attributed to an intraperitoneal radio-transmitter lodgedin the pelvic canal, causing mechanical obstruction and constipation or dystocia. This is the first reported case of an abdominal transmitter negatively interfering with pregnancy and parturition in a mammalian species. The cylindric transmitter had a diameter only slightly smaller than the pelvic canal internal measurements. The two yearlings must have had very little or no abdominal fat reserves to allow the transmitter to enter the pelvic canal. Comparisons at necropsy of young lynx in good body condition showed that a transmitter with a diameter of 2.3 cm cannot be introduced into the pelvic canal, as fat tissue limits the available pelvic canal space.

19 Other cases of negative mechanical effects of abdominal transmitters are reports of a North American 20 beaver (Castor canadensis) (Guynn et al. 1987), a silver fox (Vulpes vulpes) (Moe et al. 1995) and an American 21 badger (Taxidea taxus) (Quinn et al. 2010). These animals died due to abdominal adhesions involving the 22 transmitter and intestines. Arnemo et al. (2007) reported findings in brown bears (Ursus arctos) 3-9 years after 23 implantation, where 50% of the implants were encapsulated in the omentum and surrounded by connective 24 tissue. Bacterial cultures of samples from the capsule and the surface of the implant showed no bacterial growth, 25 and the localized reactions appeared not to have affected the animals. This aseptic tissue response can be 26 explained by local mechanical friction and foreign body reaction. So far, the implants do not seem to elicit a 27 tissue reaction in lynx. There was no reaction to implants recorded at the necropsy of two juvenile lynx found 28 dead 3.5 months after surgery, or in three other lynx from the Scandlynx project according to the SVA database. 29 At a second surgery after five months to exchange the implant in four juvenile lynx, there were no lesions or 30 reactions from the first surgery or from the implant noted (Arnemo et al. 1999). Studies using intraperitoneal

1 implants in other species also show lack of notable reactions or pathology, such as beavers sacrificed 2-4 months 2 after surgery (Davis et al. 1984), wolf cubs (Canis lycaon) (Crawshaw et al. 2007), and sea otters (Enhydra lutris) 3

from which transmitters were removed after four months (Garshelis and Siniff 1983).

4 We conclude that the size and shape of the implant caused the mortalities in the cases presented here. 5 Since the mortalities due to transmitters were noted, Scandlynx researchers have replaced the Telonics® 6 IMP/150/L implant with Telonics® IMP/400/L (95 g, 9.7x3.3 cm) (Telonics 2009), and a total of 58 7 implantations have been carried out with the latter type from 1997 through 2011. No further mortalities 8 attributed to transmitters have occurred (Scandlynx, unpublished). The internal length of the pelvic canal is about 9 6 cm in an adult female, with an oval cranial opening of about 4x5 cm, allowing the smaller transmitter model to 10 fit completely inside the pelvic canal. As there was no constipation in the female, the transmitter could have been 11 present in the pelvis for some time without obvious negative effects. Not until parturition started, did the limited 12 pelvic space cause dystocia and ultimately death.

13 Although the risk of recapture and additional surgery has to be considered, it can be favourable to 14 change the transmitter model in growing kittens as a study on lynx in Norway has shown (Arnemo et al. 1999). 15 Attaching the abdominal transmitter to the abdominal wall can prevent the implant from entering the pelvic canal 16 and also make it easier to locate for removal (McKenzie et al. 1990).

17 Reproductive interference due to abdominal transmitters in a mallard duck (Anas platyrhynchos) has 18 been reported by Korschgen et al. (1984), but previously no reproductive complications have been reported in 19 mammalian species. Studies reporting reproductive data of animals with a radio package in the abdominal cavity 20 include North American river otters (Lontra canadensis) (Reid et al. 1986, Hernandez-Divers et al. 2001), and 21 yellow-bellied marmots (VanVuren 1989).

22 The female lynx in this case had previously given birth to a litter of two kittens in 2004 and a litter of three in 23 2005. Of all the 17 female lynx equipped with an intraperitoneal radio-transmitter in the study area, six are 24 known to have reproduced successfully at least once. Six others died before the age of sexual maturity, while the 25 reproductive success of the last five is unknown (Scandlynx database). Average litter size of these female lynx 26 was 2.5 kittens, which is also the observed average litter size of female lynx marked only with collars, according 27 to Scandlynx records.

28 In conclusion, these three fatal cases were caused by the transmitter entering and lodging within the pelvic canal, 29 causing a mechanical obstruction of the large intestine in two yearling lynx and of the birth canal during delivery 30 in one lynx. Further mortality caused by intraperitoneal transmitters ceased after change of transmitter type. The

5

1	use of transmitters of a suitable size and shape do not appear to be harmful to lynx, which is important out of
2	ethical and welfare concerns in work with wildlife conservation and research.

3

4 Acknowledgments This report was possible because of the kind support of the Scandlynx research team, in 5 particular Kent Sköld, Per Ahlqvist, Peter Segerström, John Odden and John Linnell. Thanks to the help and 6 encouragement received from the team of the SVA Department of Pathology and Wildlife Disease, especially 7 Kristina Vidarsson, Jessica Åsbrink and Arne Söderberg. The fieldwork was mainly funded by The Swedish 8 Environmental Proctection Agency, The Research Council of Norway and The Norwegian Directorate for 9 Nature Management. 10 11 References 12 13 Agren EO, Nordenberg L, Mörner T (2000) Surgical implantation of radiotelemetry transmitters in European 14 badgers (Meles meles). J Zoo Wildl Med 31(1):52-55 15 Arnemo JM, Fahlman A, Madslien K, Brunberg S, Ytrehus B, Swenson JE (2007) Long-term evaluation of 16 Telonics intraperitoneal radiotransmitters in free-ranging brown bears (Ursus arctos). Proc AAZV, AAWV, 17 AYA/NAG joint conf: 96 18 Arnemo JM, Linnell JDC, Wedul SJ, Ranheim B, Odden J, Andersen R (1999) Use of intraperitoneal radio-19 transmitters in lynx (Lynx lynx) kittens: anaesthesia, surgery and behaviour. Wildl Biol 5(4):245-250 20 Crawshaw GJ, Mills KJ, Mosley C, Patterson BR (2007) Field implantation of intraperitoneal radiotransmitters 21 in eastern wolf (Canis lycaon) pups using inhalation anesthesia with sevoflurane. J Wildl Dis 43(4):711-22 718 23 Davis JR, von Recum AF, Smith DD, Guynn DC Jr. (1984) Implantable telemetry in beaver. Wildl Soc Bul 24 12(3):322-324 25 Garshelis DL, Siniff DB (1983) Evaluation of radio-transmitter attachments for sea otters. Wildlife Society 26 Bulletin 11(4):378-383 27 Guynn DC, Davis JR, von Recum AF (1987) Pathological potential of intraperitoneal transmitter implants in

beavers. J Wildl Manage 51(3):605-606

1	Hernandez-Divers SM, Kollias GV, Abou-Madi N, Hartup BK (2001) Surgical technique for intra-abdominal
2	radiotransmitter placement in North American river otters (Lontra canadensis). J Zoo Wildl Med
3	32(2):202-205
4	Koehler GM, Hall PB, Norton MH, Pierce J (2001) Implant versus collar-transmitter use on black bears. Wildl
5	Soc Bul 29(2):600-605
6	Korschgen CE, Maxson SJ and Kuechle VB (1984) Evaluation of implanted radiotransmitters in ducks. J Wildl
7	Manage 48(3):982-987
8	McKenzie AA, Meltzer DGA, LeRoux PG, Goss RA (1990) Use of implantable radiotransmitters in large
9	African carnivores. S Afr J Wildl Res 20(1):33-35
10	Moe RO, Bakken M, Haga O, Smith A (1995) Techniques for surgical implantation of radio transmitters in the
11	silver fox (Vulpes vulpes). J Zoo Wildl Med 26(3):422-429
12	Persson J, Willebrand T, Landa A, Andersen R, Segerstroem P (2003) The role of intraspecific predation in the
13	survival of juvenile wolverines (Gulo gulo). Wildl Biol 9:21-28
14	Quinn JH, Gaffney PM, Gilardi K, Murray M, Jessup DA, Johnson CK (2010) Complication associated
15	with abdominal surgical implantation of a radio transmitter in an American badger (Taxidea taxus) J Zoo
16	Wildl Med 41(1): 174-177
17	Reid DG, Melquist WE, Woolington JD, Noll JM (1986) Reproductive effects of intraperitoneal transmitter
18	implants in river otters. J Wildl Manage 50(1):92-94
19	Scandlynx (2009) Knowledge needs and work program. http://scandlynx.nina.no/ Accessed 24 April 2009
20	Telonics (2009) Implantable Transmitting Subsystems. http://www.telonics.com/products/vhfImplants/.
21	Accessed 12 October 2009
22	VanVuren D (1989) Effects of intraperitoneal transmitter implants on yellow-bellied marmots. J Wildl Manage

23 53(2):320-323

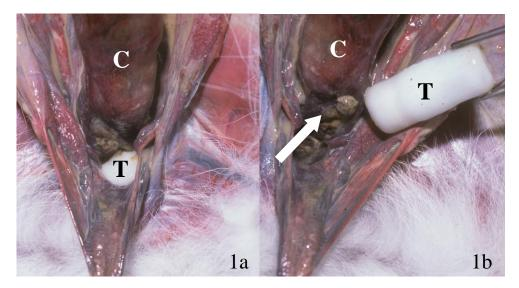

2

1

3 Fig. 1a Yearling male lynx necropsy. Close aspect of cranial pelvic aperture in the dorsal positioned body,

4 showing the transmitter (T) located in the pelvic canal and marked distention of the colon (C)

5 Fig. 1b The transmitter was not encapsulated and was easily removed from the pelvic canal. Close to the

6 transmitter, there is dark discoloration and necrosis of the colon wall, and an intralesional perforation with

- 7 leakage of intestinal contents (arrow)
- 8

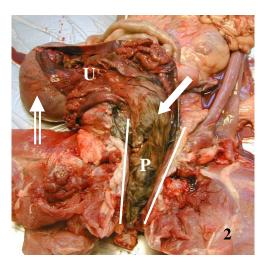

9

10 Fig. 2 Female lynx necropsy. Gross aspect of caudal abdominal area of the dorsal positioned body. The ventral

11 pelvic bones are removed to show the pelvic canal (P). The uterus (U) is excised to show the macerated full term

12 kitten, partly in the pelvic canal (arrow). Dorsal to the uterus in the pelvic canal is the transmitter (not visible in

13 figure), impeding the delivery of the kittens. A second kitten is located in the left uterine horn (open arrow) as is

14 an intravital rupture of the uterus (not visible in figure)

15